

# Autopsy of Max Shacknai

Performed Monday, July 18, 2011

Jonathan Lucas, M.D.

Medical Examiner Office

San Diego County

# Max Shacknai

- Frontal/facial impact resulted in backward movement of head and hyperextension of neck.

Abrasions and contusions

Frontal skull fracture



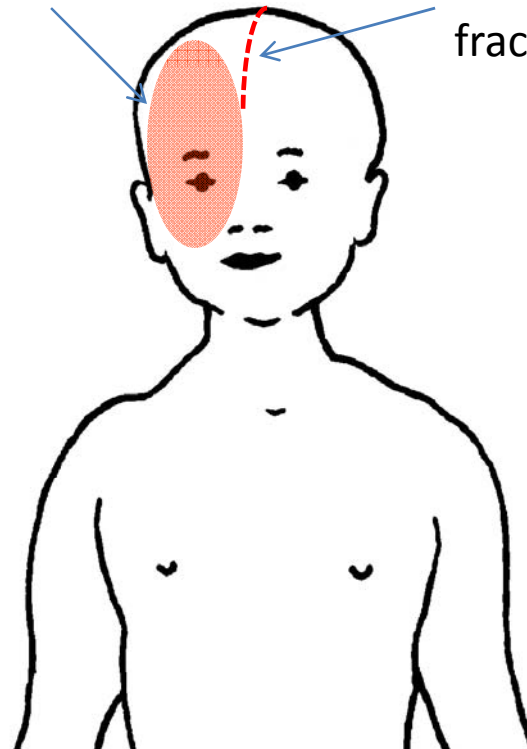

# Max Shacknai

- Hyperextension caused a high cervical spinal cord injury, without fracture.
- This injury resulted in interference with heart rate and/or breathing
- The lack of oxygen to the brain was what resulted in irreversible brain damage.



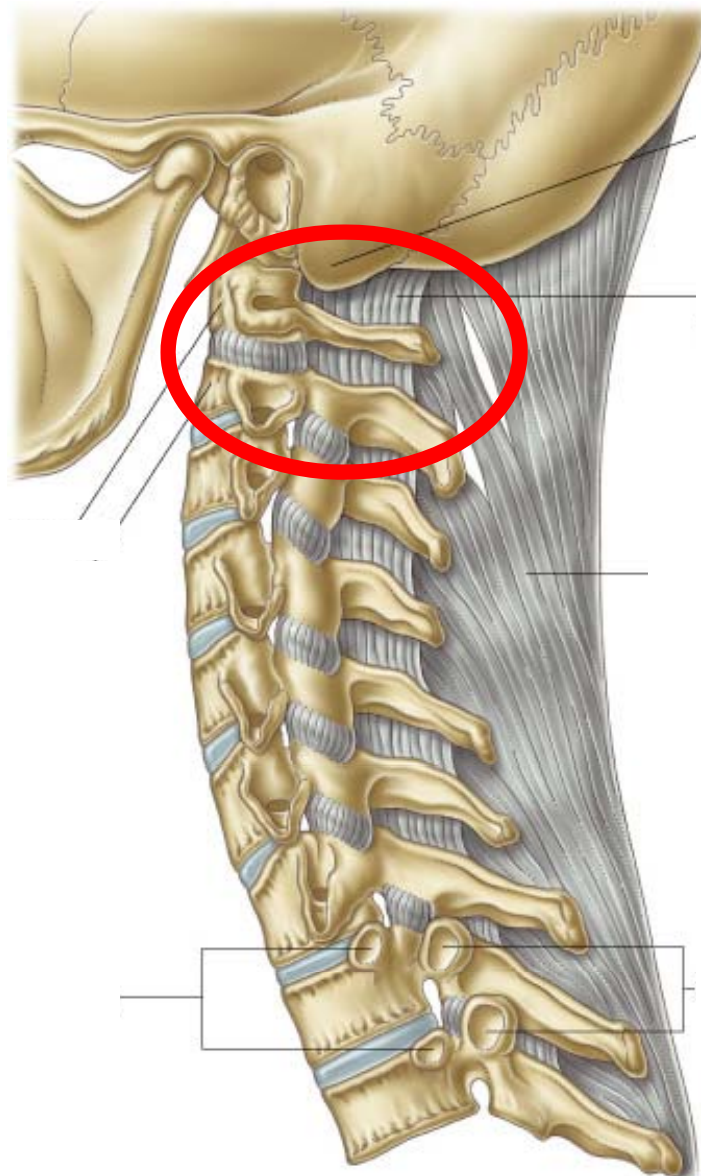

# Max Shacknai

- Patterned abrasions or scrapes on back, roughly corresponding to ribs or spinous processes (bumps down the middle of the back)



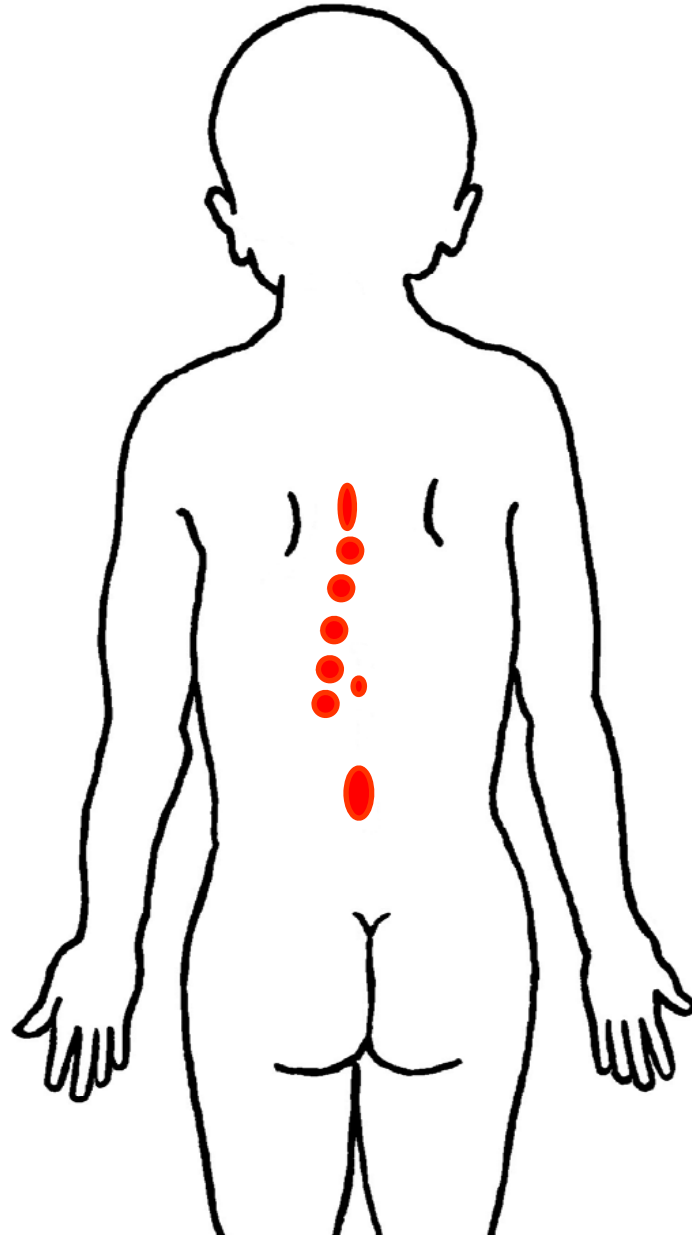

Max Shacknai

## Cause of Death

Anoxic/ischemic encephalopathy

Due to resuscitated cardiopulmonary arrest

Due to cervical spinal cord contusion

Due to blunt force trauma of head and neck

## Manner of Death

Accident